The Myobrace Appliance Therapy: Modus Operandi And Beyond: A Case Report

Dr. Chatura Hegde¹, Dr. Debasis Das², Dr. Praveena Mittal³, Dr. Sharmada⁴.

1,2,3,4</sup>(Department of Orthodontics and Dentofacial Orthopaedics, DayanandaSagar College of Dental Sciences, Bangalore, India)

Abstract: Interceptive orthodontics is that phase of orthodontics which is employed to recognize and eliminate the potential irregularities and malposition in the developing dentofacial complex. It aims to treat both dental and skeletal irregularities and also normalize aberrant functional and muscular patterns. Myofunctional appliances form an integral part of the interceptive orthodontics. Myobrace appliance is one such preformed myofunctional orthodontic device which is designed for the treatment of malocclusion in the patient in late mixed dentition. Its mechanism of action is a combination of a myofunctional device and a tooth positioner. We present a case report of a developing malocclusion in late mixed dentition stage which was intercepted successfully using this appliances. An attempt has been made to discuss the modus operandi of the myobrace appliance.

Keywords: Functional appliance, Interceptive orthodontics, Orthodontic trainers, Myobrace appliance, Mixed dentition.

I. Introduction

Early treatment of skeletal and dental malocclusion has become an indispensable part of interceptive orthodontics. The benefits of early interception of malocclusion has been well documented in orthodontic literature. ¹⁻⁴Myofunctional appliances form an integral part of interceptive orthodontics as they can normalise aberrant skeletal, dental, muscular and functional patterns.

The **Myobrace Appliance** developed by the myofunctional research \$ co. (MRC) has been directed towards improving the dental and facial esthetics of children between 5-15 years of age, instead of using traditional orthodontics. This technique not only aligns teeth (often without braces) but also corrects skeletal mal-relationship as well. It can also act as habit breaking appliance and treat abnormal muscle patterns. A case report has been presented which was treated in late mixed dentition stage with Myobrace appliance. The modus operandi and indications of these appliances has also been discussed to provide a better understanding for its usage.

1.1 Case report

A 10 year old female patient reported to the Department of Orthodontics and Dentofacial Orthopaedics, Dayanandasagar College of dental sciences, Bangalore with the chief complaint of forwardly placed upper front teeth during her late mixed dentition period.

Clinical examination showed a convex profile with retrognathic mandible and increased lower anterior facial height with incompetent lips. (Fig 1a-1c)

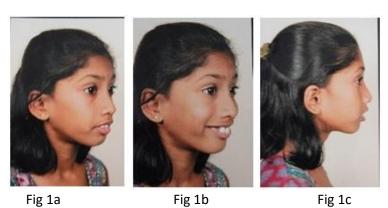

Fig: 1(a-c): Pretreatment extraoral photographs.

Intraoral examination revealed Angle's class I molar relationship bilaterally with a constricted maxillary arch. Crowding in the maxillary and mandibular anterior segments with an overjetof 6 mm and overbite of 4 mm. (Fig 2a-2e)

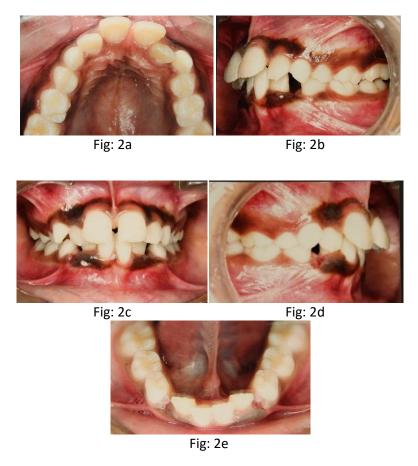

Fig 2(a-e): Pretreatment intraoral photographs.

Pretreatment cephalometric findings as shown in the table 1 indicated a developing skeletal class II on account of retrognathic mandible with increased lower anterior facial height. Upper and lower incisor were placed upright over the basal bone. The skeletal age as assessed by the cervical vertebrae showed that patient was in CVMI stage 3 indicating that 65-85% of growth was still remaining. (Fig 3a,3b)

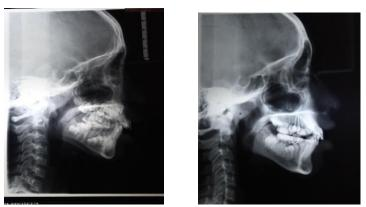

Fig 3a,3b: Lateral cephalogram at the pretreatment and post phase I.

Myobrace appliance was given to enhance the basal bone development, relieve crowding, normalize maxillo-mandibular relationship and control the vertical growth pattern. (Fig 4)

Fig 4: Myobrace appliance

As the patient was in late mixed dentition period, soldered lingual arch was given as space maintainer in the lower arch and Nance palatal button in the upper arch to utilise the leeway space judiciously along with the myobrace appliance.

The extraoral and the intraoral photographs are shown with the myobrace appliance after 12 month period of treatment. (Fig 5, 6) The appliance allowed for arch development which helped to relieve the crowding and also reduced the gumminess of her smile.



Fig 5c

Fig 5(a-c): post phase I extraoral photographs

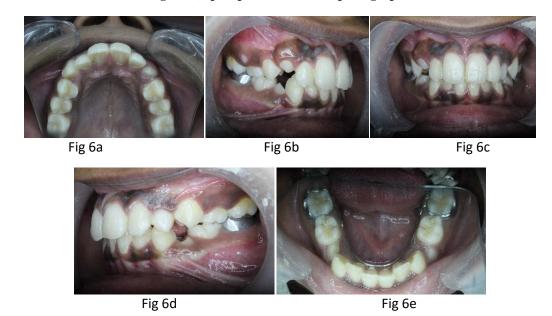

Fig 6(a-e): post phase I intraoral photographs.

The cephalometric readings of postphase 1 has also been enlisted in table 1. The appliance resulted in improving the sagittal skeletal discrepancy and controlling the vertical growth pattern and in addition to reduce the upper lip protrusion.

Cephalometric findings Pretreatment Post phase I 77 deg 79 deg SNA 75 deg SNB 74 deg ANB 5 deg 2 deg Witts appraisal AO ahead by BO by 5 mm BO ahead of AO by 1 mm Sn- GoGn 38 deg 36 deg 98 deg Sn-U1 103 deg 98 deg LI to MP 93 deg Interincisal angle 121 deg 124 deg TVL- Upperlip 4mm 6mm TVL- lowerlip -2mm -4mm

Table 1: The cephalometric readings of pre-treatment is enlisted.

II. Discussion

2.1 Modus Operandi of Myobrace Therapy:

Myobrace therapy aims at correcting the functional aberrations of the stomatognathic system namely the position and function of the tongue, abnormal nasal breathing patterns and the tonicity of the oral muscles. The treatment not only corrects skeletal mal-relationship of growing jaw bases but also intercepts habits which cause aberrant facial and dental development.

Thus the appliance therapy has the following goals

- To correct nasal breathing.
- To retrain oral facial musculature.
- To expand the constricted arch forms
- To align teeth.

2.1.1Effect on the Stomatognathic Functions:

With the Myobrace therapy, the tongue gets positioned correctly in the upper jaw. This ensures correct swallowing and breathing patterns. The appliance also retrains the oral musculature which in turn exert light forces that expand the jaws and align the teeth. The Tongue tag, guard and the elevators in the Myobrace Appliance train the tongue to position properly and prevents thumb sucking. The extended lip bumper discourages strong, overactive lip muscles thus improving their tonicity.

2.1.2 Effect on dentition and arch forms:

With the retraining of aberrant oral musculature the resulting forces are directed towards the jaws which help in expanding the arches and alignment of irregular teeth. This is enabled by the Frankel Cage which assists in widening and developing the jaws. The Air spring allows gentle and active stimulation to the growing facial and jaw muscle.

2.2 The treatment is designed for the following stages namely:

- 1) Primary dentition (junior)
- 2) Mixed dentition (kids)
- 3) Developing permanent dentition (teens)
- 4) Permanent dentition (adults)
- 5) Mixed dentition (interceptive class III)

2.3 Indication of the Myobrace appliances:

Class II Division 1 malocclusion

Class II Division 2 malocclusion

Deep bite

Open bite

Anterior upper and lower crowding.

Table 2: Myobrace appliance in all stages has a three phase appliance system as recommended by the manufacturer.

Stages	Primary dentition (Junior)	Mixed dentition (Kids)	Developing permanent dentition(Teens)	Permanent dentition (adults)	Mixed dentition Interceptive Class III
STAGE 1 Habit correction	J1 Flexible appliance with air springs	K1 Flexible appliance with air springs	T1 Flexible appliance with air springs	A1 Flexible appliance	i 3 N
Available sizes	Single size	Three size	Seven sizes	Regular and large size	Three sizes
STAGE 2 Arch development	J2 Medium hardness appliance	K2 DYNAMICOR E with Frankel Cage	T2 DYNAMICORE with Frankel Cage	A2 Medium hardness appliance	i 3
Available sizes	Single size	Three size	Single size	Regular and large size	Three sizes
STAGE 3 Tooth alignment and occlusal development	J 3 Rigid appliance with tongue tag	K 3 Rigid appliance for final alignment and retention	T 3 DYNAMICORE with Frankel Cage.	A3 Rigid appliance with tongue tag	i 3 H DYNAMICORE with Frankel Cage.
Available sizes	Single size	Three size	Seven sizes	Regular and large size	
STAGE 4 Retention	Not available	Not available	Rigid appliance with hollow tongue tag	Not available	
Available sizes			Regular and large size		

The current case was treated with K2 which was directed towards arch development. This was brought about by the help of frankel cage based upon force elimination principle. Widening of the upper and lower basal arches prompted the relief of crowding. The tongue tag helped to correct the tongue position. A short phase of fixed orthodontic correction was required to obtain the finer finishing and detailing of occlusion. (Fig 7a-7c)

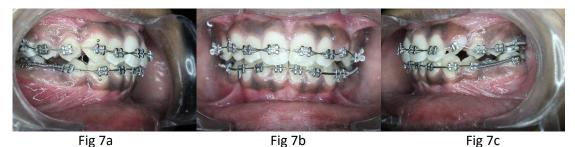

11670

Fig 7(a-c): Fixed mechanotherapy intraoral photographs.

III. Conclusion

Myobrace appliance is a removable appliance that combines the rehabilitation of the oral musculature to the properties of a dental positioner, acting on the mouth breathing, atypical swallowing and on the thumb-sucking. It can be used in replacement of other functional appliances: in fact it is a viable alternative for the treatment of malocclusions at an early age, as it acts advancing the mandible and improving dental alignment. Myobrace appliance provides brace free correction of skeletal and dental discrepancy however short phase of fixed orthodontic correction may be necessary in some patient for finishing and detailing.

References

- [1]. Proffit W, Fields H, Sarver DM. Contemporary Orthodontics. (Fourth edition, Mosby Elsevier, 2007;pp. 433-495.
- [2]. Usumez S, Uysal T, Sari Z, Basciftci FA, Karaman AI, Guray E. The effects of early preorthodontic Trainer treatment on Class II, division 1 patients. AngleOrthod2004; 74: 605-609.
- [3]. Quadrelli C, Gheorgiu M, Marchetti C, Ghiglione V. Early myofunctional approach to skeletal Class II. Mondo Orthod2002; 2: 109-122.
- [4]. Vlachakis.M, Bratu.E. Functional possibilities of prevention in orthodontics. OHDMBSC Vol. VI No. 2 June, 2007.
- [5]. Anastasi G, Dinnella A. Myobrace System: A no-braces approach to malocclusion and a myofunctional therapy device. webmedcentral orthodontics 2014;5(1):wmc004492.

- Erverdi N, Ozkan G. Acephalometric investigation of the effects of the Elastic Bite-block in the treatment of Class II division 1 [6].
- malocclusions. European Journal of Orthodontics 1995; 17: 375-384.

 Weiland F. Constant versus dissipating forces in orthodontics: the effect of initial tooth movements and root resorption. European Journal of Orthodontics 2003;25: 335-342. [7].